



King's Research Portal

DOI: 10.1002/mgg3.156

Document Version
Publisher's PDF, also known as Version of record

Link to publication record in King's Research Portal

Citation for published version (APA):

Ganetzky, R., Finn, E., Bagchi, A., Zollo, O., Conlin, L., Deardorff, M., Harr, M., Simpson, M. A., McGrath, J. A., Zackai, E., Lemmon, M. A., & Sondheimer, N. (2015). EGFR mutations cause a lethal syndrome of epithelial dysfunction with progeroid features. *Molecular genetics & genomic medicine*, *3*(5), 452-8. https://doi.org/10.1002/mgg3.156

Citing this paper

Please note that where the full-text provided on King's Research Portal is the Author Accepted Manuscript or Post-Print version this may differ from the final Published version. If citing, it is advised that you check and use the publisher's definitive version for pagination, volume/issue, and date of publication details. And where the final published version is provided on the Research Portal, if citing you are again advised to check the publisher's website for any subsequent corrections.

General rights

Copyright and moral rights for the publications made accessible in the Research Portal are retained by the authors and/or other copyright owners and it is a condition of accessing publications that users recognize and abide by the legal requirements associated with these rights.

- •Users may download and print one copy of any publication from the Research Portal for the purpose of private study or research.
- •You may not further distribute the material or use it for any profit-making activity or commercial gain •You may freely distribute the URL identifying the publication in the Research Portal

Take down policy

If you believe that this document breaches copyright please contact librarypure@kcl.ac.uk providing details, and we will remove access to the work immediately and investigate your claim.

Download date: 27. Dec. 2024

Molecular Genetics & Genomic Medicine



ORIGINAL ARTICLE

EGFR mutations cause a lethal syndrome of epithelial dysfunction with progeroid features

Rebecca Ganetzky^{1,2}, Erin Finn³, Atrish Bagchi⁴, Ornella Zollo³, Laura Conlin⁵, Matthew Deardorff^{1,2}, Margaret Harr², Michael A. Simpson⁶, John A. McGrath^{7,8}, Elaine Zackai^{1,2}, Mark A. Lemmon⁴ & Neal Sondheimer^{1,3}

Keywords

Epidermal growth factor, ichthyosis, progeria, receptor protein-tyrosine kinase

Correspondence

Neal Sondheimer, Department of Pediatrics, The Children's Hospital of Philadelphia, Philadelphia, Pennsylvania 19104. Tel: 215 590 3376; Fax: 215 590 3850; E-mail: sondheimer@email.chop.edu

Funding Information

This work was supported by the Foerderer Foundation of the Children's Hospital of Philadelphia (to N. S.); R01-CA079992 (to M. A. L.), National Institutes of Health T32 (grant number 5T32GM008638-18 to R. G.; and grant number T32-GM0082075 to A. B.).

Received: 27 February 2015; Revised: 16 April 2015; Accepted: 21 April 2015

Molecular Genetics & Genomic Medicine (2015); 3(5): 452–458

doi: 10.1002/mgg3.156

Introduction

Epidermal growth factor receptor (EGFR, OMIM 131550) plays critical roles in organismal development by transducing an extracellular signal to guide growth and differentiation of multiple tissue types (Sibilia et al. 2007). The disruption of *EGFR* in mouse model systems causes strain-specific lethality and prominent effects upon heart, brain, and epithelial tissues (Sibilia and Wagner 1995; Threadgill

Abstract

The epidermal growth factor receptor (EGFR) is part of a large family of receptors required for communicating extracellular signals through internal tyrosine kinases. Epidermal growth factor (EGF) signaling is required for tissue development, whereas constitutive activation of this signaling pathway is associated with oncogenic transformation. We identified homozygous c.1283G>A (p.Gly428Asp) mutations in the extracellular domain of EGFR in two siblings. The children were born prematurely, had abnormalities in skin and hair, suffered multisystem organ failure, and died in the neonatal period from intestinal perforation. EGF failed to induce mutated receptor phosphorylation in patientderived fibroblasts and activation of downstream targets was suppressed. The heterologously expressed extracellular domain was impaired in stability and the binding of EGF. Cells from the affected patient undergo early senescence with accelerated expression of β -galactosidase and shortened telomeres at all passages when compared to controls. A comparison of homozygous inherited regions from a separate report of a patient from the same ethnic background and EGFR genotype confirms the pathogenicity of EGFR mutations in congenital disease.

et al. 1995; Hansen et al. 1997). Naturally occurring mouse models with point mutations in *EGFR* (*waved-2*) have defects in hair and eyelid opening (Luetteke et al. 1994).

Studies of the role of EGFR in organ and tissue development have been nearly overshadowed by the discovery of the role of activating *EGFR* mutations in tumor biology (Pao and Chmielecki 2010). *EGFR* is overexpressed in a range of epithelial tumor types, and somatic mutations in *EGFR* were found to mediate the susceptibility of

¹Department of Pediatrics, The University of Pennsylvania, Philadelphia 19104, Pennsylvania

²Division of Genetics, The Children's Hospital of Philadelphia, Philadelphia 19104, Pennsylvania

³Division of Biochemical Genetics, The Children's Hospital of Philadelphia, Philadelphia 19104, Pennsylvania

⁴Department of Biochemistry and Biophysics and Graduate Group in Biochemistry and Molecular Biophysics, The University of Pennsylvania, Philadelphia 19104, Pennsylvania

⁵Department of Pathology, The University of Pennsylvania, Philadelphia 19104, Pennsylvania

⁶Department of Medical and Molecular Genetics, King's College London, London, United Kingdom

⁷St. John's Institute of Dermatology, King's College London, London, United Kingdom

⁸The Centre for Dermatology and Genetic Medicine, University of Dundee, Dundee, United Kingdom

non-small cell lung cancer to gefitinib, a chemotherapeutic that inhibits the kinase activity of *EGFR* (Lynch et al. 2004). Although several agents have been developed to block EGFR activity, resistance through the activation of alternative kinases remains a ubiquitous problem (Niederst and Engelman 2013).

Investigators recently described a homozygous mutation in the extracellular domain of *EGFR* (c.1283G>A (p.Gly428Asp)) in a patient with a profound inflammatory skin disease who died from cutaneous infection (Campbell et al. 2014). These features mimicked dermatological complications that are typically seen in patients treated with agents that inhibit EGFR activity (Agero et al. 2006). We report here two siblings with the identical mutation with a related phenotype causing death in the neonatal period from intestinal perforation. Our studies confirm that loss of function mutations in *EGFR* causes a complex syndrome with both progeroid phenotypic and cellular features.

Material and Methods

Molecular confirmation

Amplification and sequencing of exon 11 of *EGFR* was performed using: 5' AGCCTCTTCGGGGTAATCAG and 5' TGCTTCTGTGTCCACTCCAG.

Downstream targets

Dermal fibroblasts from patient 2 and an unrelated control were incubated with 50 ng/mL epidermal growth factor (EGF) for 15 min. The expression of JUN, MYC, and FOS was analyzed on 2 μ g of cDNA for each sample by real-time PCR (Applied Biosystems, Grand Island, NY, USA). Three experiments were performed on four replicates of each sample. Representative data from one experiment are shown. GAPDH expression was used as a control. Statistical significance was determined using one-way analysis of variance.

Progeroid analysis

Telomere length was quantitated using TeloTAGGG Telomere Length Assay (Roche, Basel, Switzerland) according to the written protocol. β -galactosidase staining was performed using the Senescence β -galactosidase kit (Cell Signaling, Danvers, MA, USA).

Serial passaging

Dermal fibroblasts from patient 2 and a control individual were grown in Dulbecco's Modified Eagle Medium

(DMEM) (Life Technologies, Grand Island, NY, USA), supplemented with 10% fetal bovine serum (FBS) and 0.5% uridine. Cells were plated in triplicate at a cellular density of 100,000 cells/well weekly from sequential passages. Cells were counted every week from passage 6 to 23

Western blots

Nearly confluent fibroblasts were serum starved for 24 h. Cells were incubated with EGF at a concentration of 50 ng/mL for 0, 30, or 60 min. Immunoblotting was performed using EGFR antibodies at a concentration of 1:2000 (Thermo scientific, Danvers, MA, USA), and phospho-EGFR antibodies at a concentration of 1:1000 (Cell Signaling, Danvers, MA, USA).

Protein purification

Histidine-tagged sEGFR^{WT} and sEGFR^{G428D} were expressed in baculovirus-infected Sf9 cells as previously described (Ferguson et al. 2000; PMID 10970856) and purified by nickel-NTA and size exclusion chromatography. Protein was >80% pure by Coomassie staining.

Surface plasmon resonance

EGF was immobilized by amine coupling to an activated CM5 surface as previously described (Ferguson et al. 2000; PMID 10970856). sEGFR $^{\rm WT}$ and sEGFR $^{\rm G428D}$ proteins were flowed over this surface as well as a control surface at a flow rate of 10 μ L/min for 10 min, which was sufficient to reach equilibrium even at low receptor concentrations. The relative responses shown in Figure 5 were fit to Langmuir single-site binding isotherms in Prism 6.0 (Graphpad, La Jolla, CA, USA).

Growth curve

Control and patient fibroblasts were plated at a cellular density of 50,000 cells/well. Three media conditions were used: DMEM supplemented with 10% FBS, or DMEM supplemented with 5 μ g/mL insulin, 40 ng/mL dexamethasone, and 50 μ g/mL ascorbic acid with or without 50 ng/mL of EGF.

Variant submission

This variant has been submitted to the Leiden Online Variant Database, a public gene variant database. This information can be accessed at http://egfr.lovd.nl. The reference wild-type sequence is RefSeq NM_005228.3.

Results

Patient phenotype

We evaluated two siblings from a consanguineous Roma family. *Patient 1* was born at 34 weeks gestation. She had severe intrauterine growth restriction, nephromegaly, and renal tubulopathy. Weight, length, and head circumference

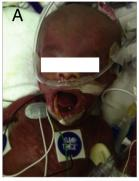

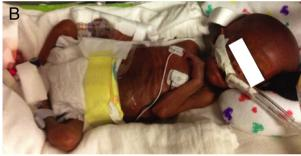

Figure 1. Physical features of the affected siblings. The sister (A) was photographed at 2 months of age and the brother (B) at 3 weeks of age.

were less than the first percentile (at 2 months weight and head circumference were 50th percentile for 33.5 weeks' gestation; length was 50th percentile for 32 weeks' gestation). She had craniofacial dysmorphism with pseudohydrocephalus, a progeroid appearance, striking desquamation with ichthyotic, hyperpigmented, translucent skin, absence of subcutaneous fat and sparse, stiff hair (Fig. 1A). She had progressive abdominal distention and passed away after intestinal perforation at 3 months of age.

Patient 2 was born at 33 weeks gestational age following a pregnancy complicated by polyhydramnios requiring therapeutic amniocentesis. He had ventilator-dependent respiratory failure, grade IV intraventricular hemorrhage, pancytopenia, liver failure, and severe intrauterine growth retardation. His birth weight was 1195 g, and which is less than the first percentile, as were his length and head circumference (weight was 50th percentile for 29 weeks; length was 50th percentile for 30.5 weeks and head circumference was 50th percentile for 31 weeks.) He had a similar appearance to patient 1 (Fig. 1B) with apparent macrocephaly and an inverted triangular appearance to his face, a progeroid appearance; thin, translucent hyperpigmented, dry and ichthyotic skin, absence of subcutaneous fat, absent scalp hair, and sparse eyebrows. A skin biopsy was performed and showed thin dermis, lymphocytic infiltration of hair follicles, and wiry appearing collagens (Table 1).

Genomic DNA from patients 1 and 2 was analyzed by single-nucleotide polymorphism microarrays. Two large shared regions of homozygosity were identified; a 2.8 Mb region on chromosome 2p (chr2:38,029,531-40,857,899) and a 32.9 Mb region on chromosome 7 chr7: 45,297,878-78,234,264.) Whole-exome sequencing identified four

Table 1. Comparison of phenotype between the patients reported here, the patient reported by Campbell et al. (2014) and the waved-2 mouse model.

	Patient 1	Patient 2	Campbell et al.	Waved-2 mouse model
Polyhydramnios	_	+	+	_
Premature birth	+ (34 weeks)	+ (33 weeks)	+ (34 weeks)	_
IUGR	+	+	+	+
Alopecia	+	+	+	+
Aged facial appearance	+	+	_	N.A.
Pseudohydrocephalus	+	+	_	_
Skin desquamation	+	+	+	Abnormal skin architecture
Ichthyosis	+	+	+	N.A.
Acquired skin inflammation	N.A.	N.A.	+	+
Absent subcutaneous fat	+	+	_	_
Trichomegaly	_	_	+	N.A.
Nephromegaly	+	+	+	Renal malformations
Intestinal perforation	+	+	_	Susceptible to colonic injury
Recurrent vomiting/diarrhea	+	+	+	_
Recurrent infections	_	_	+	_
Respiratory difficulties	_	+	+	-

homozygous mutations between these two regions in patient 1, as well as two shared homozygous changes outside of the large regions of homozygosity (Table S1). *EGFR*:c.1283G>A (p.Gly428Asp) was selected for further analysis as the other mutations lacked apparent relevance to the phenotype.

EGF signaling is impaired in patient cell lines

Binding of EGF by EGFR activates a sequence of receptor tyrosine kinases and regulates nuclear transcription. Dermal fibroblast cell lines were generated from patient 2 and a control individual. EGF-induced expression of JUN, FOS, and MYC were assessed using real-time PCR. Despite robustly inducing these immediate early gene products in control fibroblasts as expected (Fig. 2A), EGF was not able to increase their expression in the patient-derived cells (JUN, P = 0.0001 FOS: P < 0.0001, MYC: P < 0.0001; Fig. 2A). Similarly, whereas EGF supplementation will allow control fibroblasts to grow in a minimal medium containing insulin, ascorbic acid, and dexamethasone (IAD), EGF failed to support the growth of patient-derived cells in the same medium (Fig. 2B and C) – reflecting a loss of EGFR function.

Direct assessment of EGFR Function

To evaluate levels of EGFR expression and ligand-induced activation, we probed western blots of cell lysates with antibodies against EGFR and phospho-EGFR. EGFR levels in the patient-derived cell line were substantially reduced in comparison to an unaffected control (Fig. 3A, top). Tyrosine autophosphorylation of EGFR in response to EGF or serum addition was robust in control cells. (Fig. 3A, bottom). but could not be detected in patient-derived samples. This suggests that both the level and activity of EGFR Gly428Asp are strongly impaired. To confirm that the observed phosphorylation in control cells was EGFR-specific, we repeated the experiment in the presence of the EGFR inhibitor gefitinib, which entirely inhibited phosphorylation in the control cells and lacked any effect in the patient sample (Fig. 3B).

Previous studies have shown that EGFR levels decrease following activation as the receptor is internalized and degraded (Beguinot et al. 1984). We reasoned that if the EGFR: c.1283G>A (p.Gly428Asp) mutation prevented proper localization of EGFR or its ability to bind to EGF, we should see no alteration of receptor levels following administration of the ligand in the patient cells. Indeed, whereas EGF strongly reduced the levels of EGFR at 30 and 90 minutes following stimulation of wild-type cells, it had no detectable effect upon the EGFR Gly428Asp levels

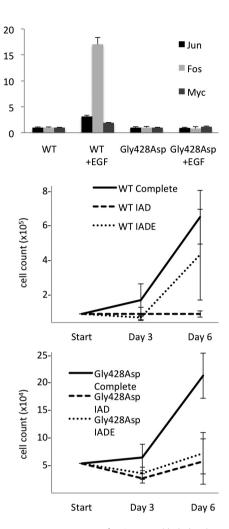

Figure 2. Downstream targets of EGF, Jun (dark bars), Myc (grey bars), and Fos (light bars), are increased in response to stimulation with EGF in control cells, but not patient cells (A). Growth of control cells in a minimal media of insulin, dexamethasone, and ascorbic acid (IAD) (lightest line) can be rescued with EGF treatment (IADE) (middle line) (B), whereas patient cell growth cannot be rescued with EGF (middle line) (C).

in the patient cell line (Fig. 3C). These results build upon the previous finding that EGFR^{Gly428Asp} is mislocalized to the cytoplasm, where it is unaffected by ligand (Campbell et al. 2014).

EGFR^{Gly428Asp} binds to EGF with reduced affinity in vitro

To evaluate the effect of the EGFR:c.1283G>A (p.Gly428Asp) mutation on the ability of EGFR to bind its ligands, we generated purified recombinant EGFR extracellular region (sEGFR) as described and used surface plasmon resonance to measure ligand binding as described (Ferguson et al. 2000). During purification of

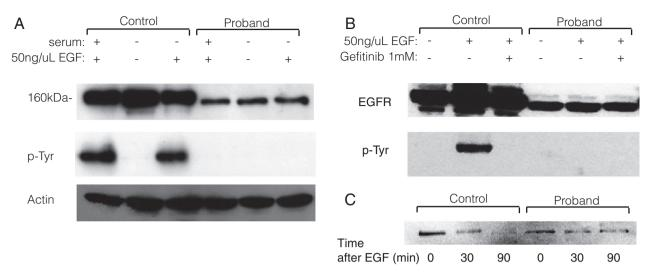

Figure 3. Western blot shows higher levels of EGFR in control compared to patient samples, and higher levels of p-EGFR following EGF stimulation in controls samples, as compared to patients (A). Addition of the EGFR kinase inhibitor gefitinib eliminates EGFR phosphorylation following EGF stimulation and does not change overall EGFR levels (B). Levels of EGFR are decreased at 30 and 90 min following EGF stimulation in control cells, but are unchanged at the same time points in patient cells (C).

the c.1283G>A (p.Gly428Asp)-mutated sEGFR variant (sEGFR Gly428Asp), it was found to run as a broad peak in size exclusion chromatography, indicating a degree of misfolding and aggregation. The resulting purified sEG-FR G428D protein bound EGF approximately 100-fold more weakly than wild-type sEGFR (Fig. 4). These data suggest that the EGFR:c.1283G>A (p.Gly428Asp) mutation causes EGFR's extracellular region to fold incorrectly, consistent with both reduced levels of the protein in patient-derived cells (and efforts to express $EGFR^{Gly428Asp}$ exogenously) and loss of EGF binding. Glycine 428 is on one of the ligand-binding domains in EGFR (domain III), but is distant from the ligand-binding site. Its substitution with an aspartate would project that acidic residue into the

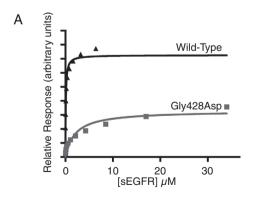

Figure 4. Binding of wild-type and G428D sEGFR to immobilized EGF, assessed using surface plasmon resonance (SPR). Equilibrium responses relative to a blank surface are plotted as a function of injected receptor concentration.

hydrophobic core of domain III, likely resulting in impaired folding and/or stability.

Analysis of cellular senescence

Because of the progeroid appearance of the patients, we evaluated several markers of cellular senescence. Telomere length was shorter in patient cells as compared to controls and the observed shortening of telomere length in culture was accelerated (Fig. 5A). We evaluated the replicative capacity of patient and control fibroblasts by serially passaging cells and found that the *EGFR*^{Gly428Asp} patient cell line had impaired replication at late passage when compared to control cells (Fig. 5B). Finally, we examined senescence-associated beta-galactosidase staining. At passages where there was no notable staining in control fibroblast cell lines we found extensive beta-galactosidase expression in patient cells (Fig. 5C).

Genomic comparison to previously reported patient

The identification of a previously undescribed mutation in patients from the same ethnic background in this study and that of Campbell, et al. suggests that the patients may be related; however, there is no overlap in the pedigrees reported by the families, and the patient seen by Campbell et al. (2014) was seen in Poland and the United Kingdom, while the patients reported here have lived in Eastern USA for multiple generations. Therefore, to further assess relatedness, we compared exome data from

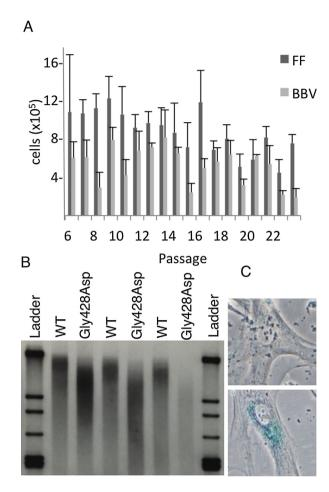

Figure 5. Increased senescence is associated with the G428D mutation as evidenced by decreased replicative capacity over serial passages (A), increased telomere shortening over serial passages (B), and increased beta-galactosidase staining (C).

our patient 1 and the previously reported patient (Fig. S1) We selected 75 very rare variants (<1% of the general population) reported in our patient. We found that six of those rare variants were shared between the two patients, spread across several chromosomes. *EGFR*^{Gly428Asp} was the only rare homozygous variant shared between the two patients. Supporting the hypothesis of a shared ancestor, both patient 2 and the patient reported by Campbell et al. (2014) share a polymorphism in *EGFR*, which is present in 30% of the general population. However, the shared chromosomal region on chromosome 7 is maximally 600 KB based on the most proximal unshared mutations. We conclude that the patients are likely related but the common ancestors are distant.

Discussion

Receptor tyrosine kinases are used to mediate a broad variety of extracellular to nuclear signals for growth and

differentiation. Defects in several of these proteins cause recognizable syndromes including defects in the insulin receptor in Donohue syndrome and *NTRK1* in Type II familial dysautonomia (Robertson et al. 2000). Evidence in this study and in the analysis of an additional affected patient from the same ethnic background shows that a failure of EGFR signaling leads to a complex phenotype with marked defects in epithelial formation and gut integrity.

Based upon our evidence, we suggest that EGFR Gly428Asp has a range of defects. First, the protein has reduced stability and binding of EGF in vitro. Second, EGF cannot stimulate receptor tyrosine kinase activity. Finally, the reduced levels of EGFR Gly428Asp in unstimulated cells suggest that the protein is either unstable or localizes to a cellular compartment where its turnover is increased.

These findings are consistent with the previous findings by Campbell, et al. Both this study and the previous study found a reduced quantity of EGFR and that the protein present is poorly stimulated, which is consistent with either a defect in the EGF-binding domain, or cytoplasmic mislocalization of mutant EGFR as found by Campbell, et al. The previous study showed an increased amount of constitutive endocytosis, which helps explain the low levels of EGFR. Here, we show that ligand-stimulated endocytosis, a physiologic process that initiates the EGFR signaling cascade, is decreased, which helps explain the decreased activation of downstream targets.

It appears that the patients in our study and that of Campbell, et al. are distantly related; however, the small size of the shared region, the limited shared genetic material, and the recurrence of disease in geographically distinct members of the same ethnic group is a concerning finding, suggesting that this mutation may be an underrecognized cause of congenital illness in the Roma population.

During our evaluation, we considered that the patients might phenotypically resemble other patients with Wiedemann-Rautenstrauch syndrome (WRS; also known as neonatal progeria), particularly in consideration of the facial shape, lack of hair, hyperpigmentation, and translucent skin. We evaluated samples from several other patients carrying this diagnosis and did not identify mutations in *EGFR* (data not shown). WRS remains a clinical diagnosis that lacks a clear etiology and may arise from several different genetic defects. It is possible that further studies may show that a subset of patients with WRS have mutations in *EGFR* and we would recommend screening suspected patients with WRS for *EGFR* mutations.

Amplification or activating mutations in *EGFR* has been observed in a wide range of human malignancies. Tumors with these genetic alterations are typically responsive to targeted therapies against EGFR, but invariably develop resistance to anti-EGFR therapies after exposure by the activation of alternative receptor tyrosine

kinases. It is interesting to consider how developmental pathways in affected patients may have compensated for the loss of EGFR activity through the action of alternative receptor tyrosine kinase. Future studies of cellular development in the absence of EGFR signaling may provide important clues to the pathways that are used in the escape from EGFR inhibition.

Acknowledgments

We gratefully acknowledge the assistance of Abhimanyu Garg, the Progeria Research Foundation, Thomas Glover, Bernd Wollnik who provided additional samples for testing.

Conflict of Interest

The authors have no conflicts of interest.

References

- Agero, A. L. C., S. W. Dusza, C. Benvenuto-Andrade, K. J. Busma, P. Myskowski, A. C. Halpern, et al. 2006. Dermatologic side effects associated with the epidermal growth factor receptor inhibitors. J. Am. Acad. Dermatol. 55:657–670. doi:10.1016/j.jaad.2005.10.010
- Beguinot, L., R. M. Lyall, M. C. Willillingham, and I. Pastan. 1984. Down-regulation of the epidermal growth factor receptor in KB cells is due to receptor internalization and subsequent degradation in lysosomes. Proc. Natl. Acad. Sci. USA 81:2384–2388.
- Campbell, P., P. E. Morton, T. Takeichi, A. Salam, N. Roberts, L. E. Proudfoot, et al. 2014. Epithelial inflammation resulting from an inherited loss-of-function mutation in EGFR. J. Invest. Dermatol. 134:2570–2578. doi:10.1038/jid.2014.164
- Ferguson, K. M., P. J. Darling, M. J. Mohan, T. L. Macatee, and M. A. Lemmon. 2000. Extracellular domains drive homo- but not hetero-dimerization of erbB receptors. EMBO J. 19:4632–4643. doi:10.1093/emboj/19.17.4632
- Hansen, L. A., N. Alexander, M. E. Hogan, J. P. Sundberg, A. Dlugosz, D. W. Treadgill, et al. 1997. Genetically null mice reveal a central role for epidermal growth factor receptor in the differentiation of the hair follicle and normal hair development. Am. J. Pathol. 150:1959–1975.
- Luetteke, N. C., H. K. Phillips, T. H. Qiu, N. G. Copeland, H. S. Earp, N. A. Jenkins, et al. 1994. The mouse waved-2 phenotype results from a point mutation in the EGF receptor tyrosine kinase. Genes Dev. 8: 399–413.

- Lynch, T. J., D. W. Bell, R. Sordella, S. Gurubhagavatula, R. A. Okimoto, B. W. Brannigan, et al. 2004. Activating mutations in the epidermal growth factor receptor underlying responsiveness of non-small-cell lung cancer to gefitinib. N. Engl. J. Med. 350:2129–2139. doi:10.1056/NEJMoa040938
- Niederst, M. J., and J. A. Engelman. 2013. Bypass mechanisms of resistance to receptor tyrosine kinase inhibition in lung cancer. Sci. Signal. 6:re6. doi: 10.1126/scisignal.2004652
- Pao, W., and J. Chmielecki. 2010. Rational, biologically based treatment of EGFR-mutant non-small-cell lung cancer. Nat. Rev. Cancer 10:760–774. doi:10.1038/nrc2947
- Robertson, S. C., J. Tynan, and D. J. Donoghue. 2000. RTK mutations and human syndromes: when good receptors turn bad. Trends Genet. 16:368. doi:10.1016/S0168-9525(00) 02077-1
- Sibilia, M., R. Kroismayr, B. M. Lichtenberger, A. Natarajan, M. Hecking, and M. Holcmann. 2007. The epidermal growth factor receptor: from development to tumorigenesis. Differentiation 75:770–787. doi:10.1111/j.1432-0436.2007.00238.x
- Sibilia, M., and E. F. Wagner. 1995. Strain-dependent epithelial defects in mice lacking the EGF receptor. Science 269:234–238.
- Threadgill, D. W., A. A. Dlugosz, L. A. Hansen, T. Tennenbaum, U. Lichti, D. Yee, et al. 1995. Targeted disruption of mouse EGF receptor: effect of genetic background on mutant phenotype. Science 269:230–234.

Supporting Information

Additional Supporting Information may be found in the online version of this article:

- **Figure S1.** Evaluation of 75 rare variants present in patient 1 in the patient reported by Campbell et al. shows multiple shared variants; only one rare variant is homozygous in both patients *EGFR* G428D (A). Comparison of phenotype between our patients and the patient reported by Campbell et al. (B).
- **Figure S2.** Pedigree of the affected patients shows an estimated coefficient of relationship of 6.25%. There is no known relationship between these patients and the patient reported by Campbell et al.
- **Table S1.** Shared homozygous changes between patient 1 and patient 2. Only *EGFR* was selected as a putative candidate based on known gene function.